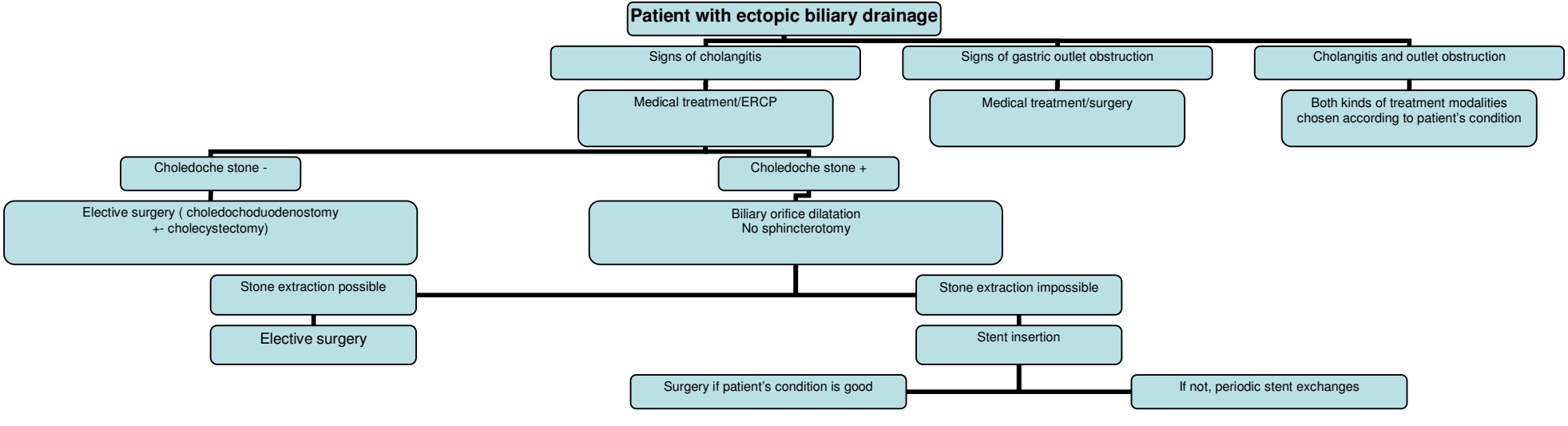
Patient with ectopic biliary drainage
Signs of cholangitis
Signs of gastric outlet obstruction
Cholangitis and outlet obstruction
Medical treatment/ERCP
Medical treatment/surgery
Both kinds of treatment modalities chosen according to patient's condition
Choledoche stone -
Choledoche stone +
Elective surgery (choledochoduodenostomy +- cholecystectomy)
Biliary orifice dilatation No sphincterotomy
Stone extraction possible
Stone extraction impossible
Elective surgery
Stent insertion
Surgery if patient's condition is good
If not, periodic stent exchanges