Decorin

Versican

Breast carcinoma with MD



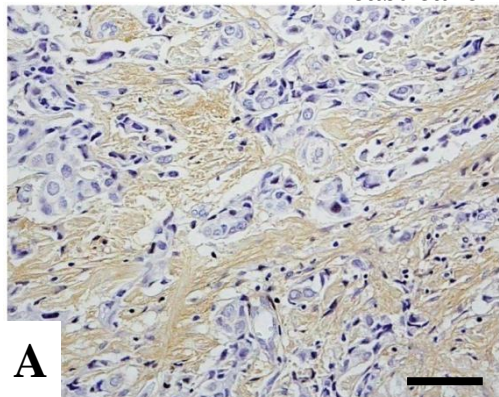

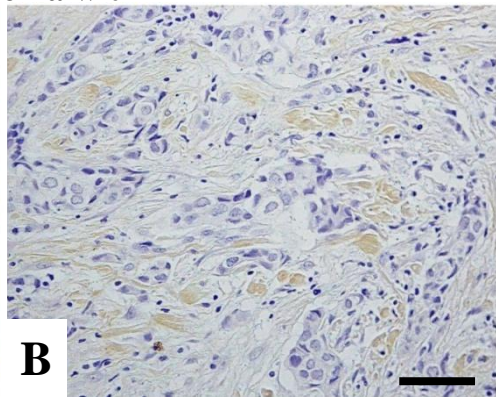

Breast carcinoma with MAMCs



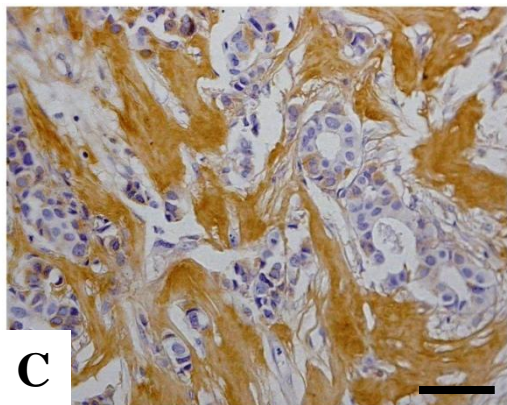

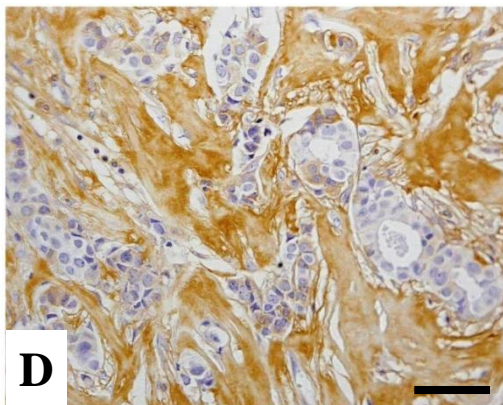

Normal breast with MAMCs

