Meniscus were removed



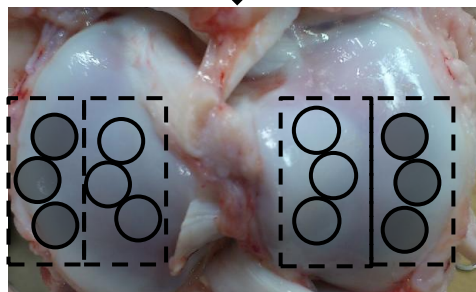

Uncovered by menisci: ○
Covered by menisci: ●



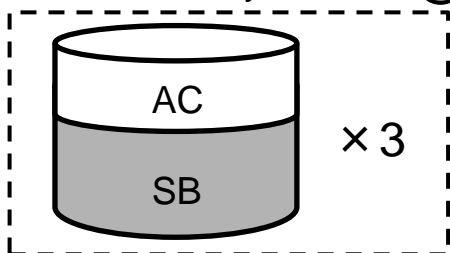

Osteochondral plugs from each region of medial and lateral tibial cartilage



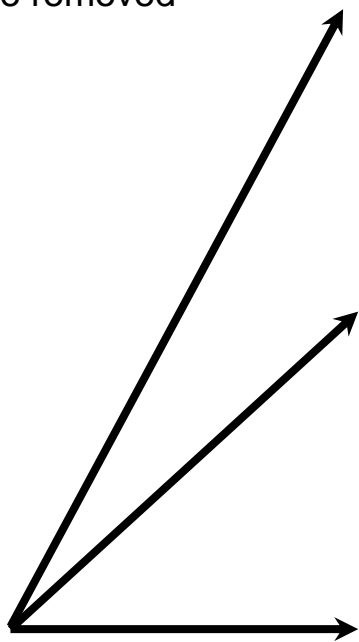

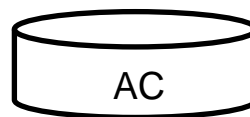

AC
Mechanical analysis



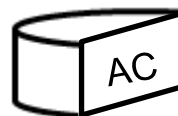

AC
Histological analysis



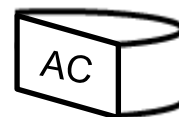

AC
SEM analysis



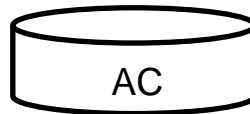

AC
Water content analysis



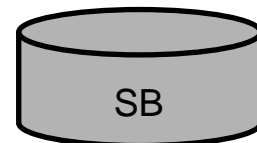

SB
Micro – CT analysis