

Mucopolysaccharidosis I



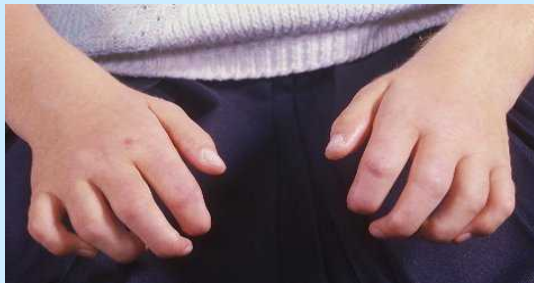

Photo: J. Edmond Wraith

Juvenile Arthritis



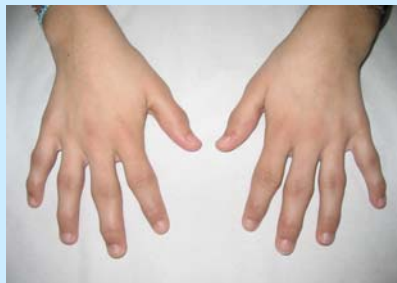

Photo: Rolando Cimaz



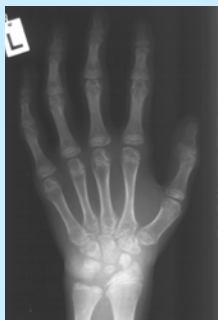

Photo: Bianca Link

Attenuated



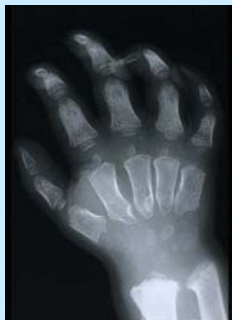

Photo: J. Edmond Wraith

Severe



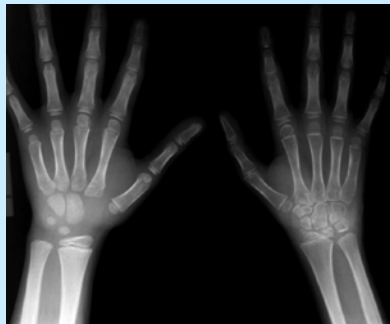

Photo: Rolando Cimaz