QUARTZ (Mulvenna et al. [17]) randomized between WBRT 4 Gy x5 and BSC Inclusion and exclusion criteria:

- Uncertainty in the clinicians' or patients' minds about the potential benefit of WBRT
- Unsuitable for either surgery or stereotactic radiotherapy
- No previous radiotherapy to the brain

Patient characteristics from Table 1 of the publication:

- Age 38-85 years
- 30% had 1 brain metastasis
- KPS was 50-90 with very few exceptions
- Patients with or without extracranial metastases were eligible

Patient 1: 3 brain metastases (same side, close to each other), lung controlled, liver metastases

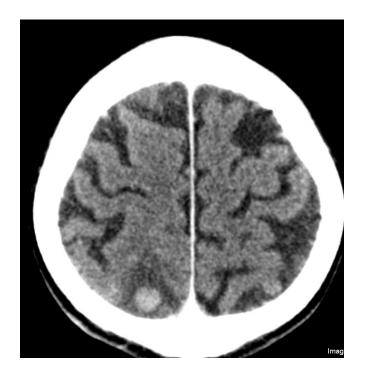

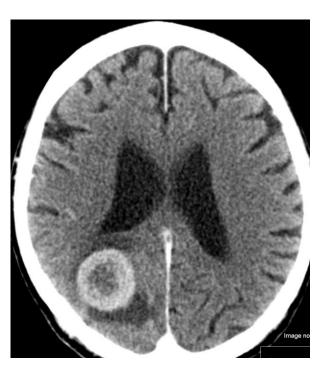

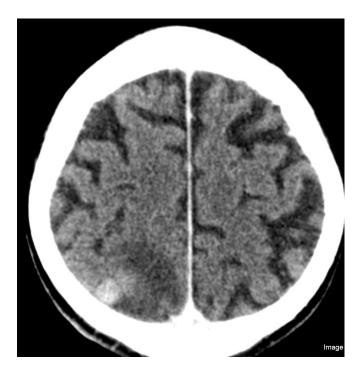

Patient 2: 2 brain metastases, lung uncontrolled local stage IIIA, several other distant metastases

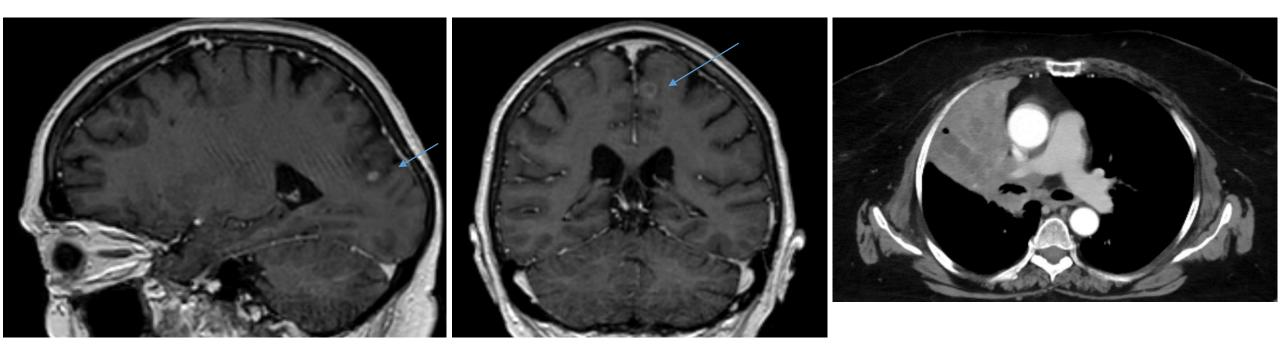

Patient 3: 3 brain metastases, lung uncontrolled local stage IIIA, several other distant metastases

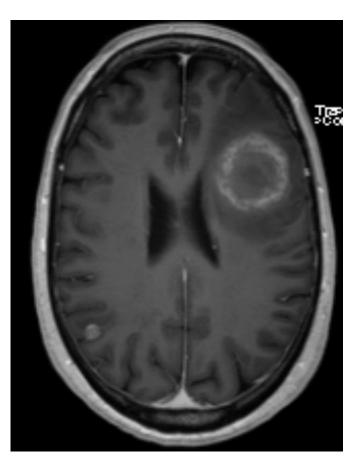

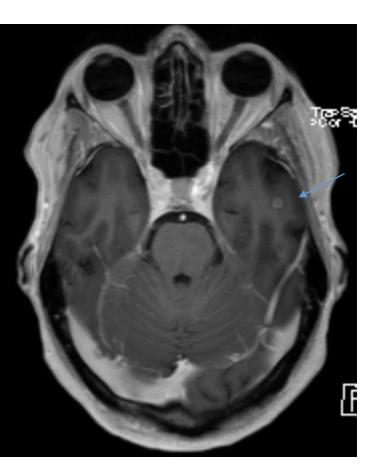

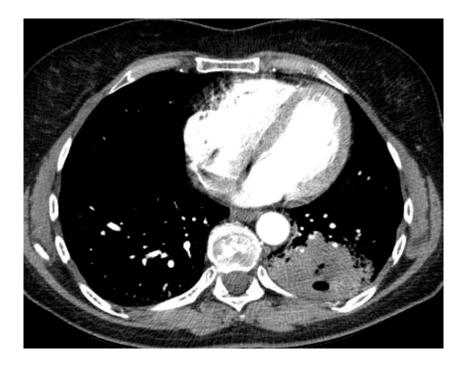

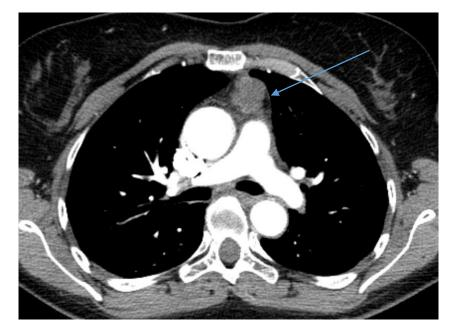

Patient 4: 1 brain metastasis, lung uncontrolled with malignant pleural effusion, several other distant metastases

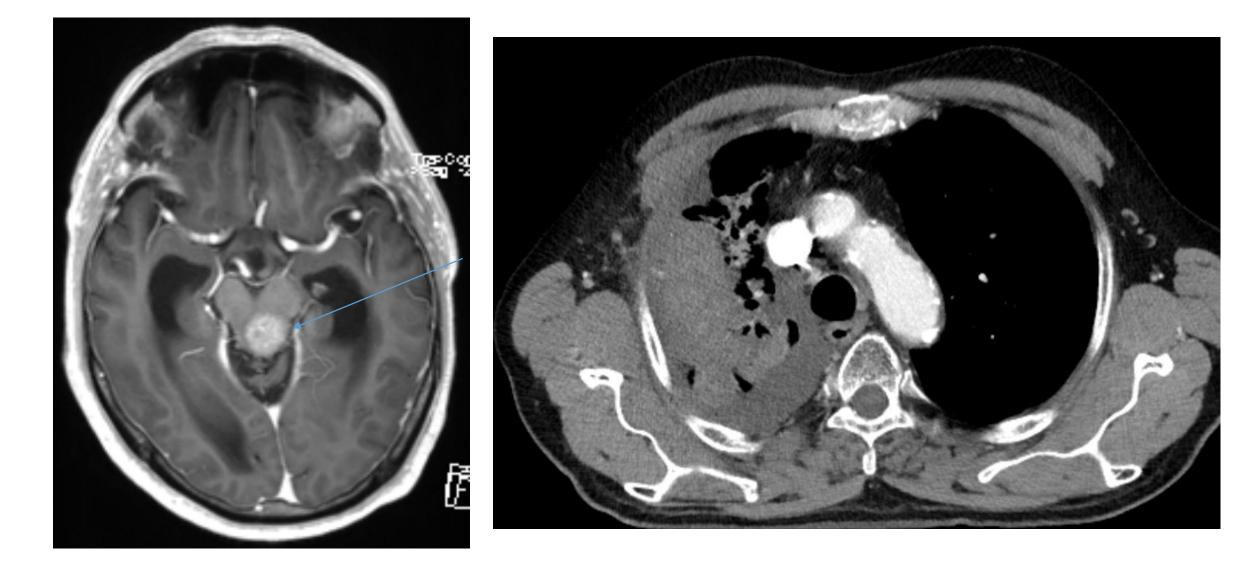

Patient 5: 7 brain metastases (6 supratentorial on both sides), lung uncontrolled local stage IIIA, several other distant metastases

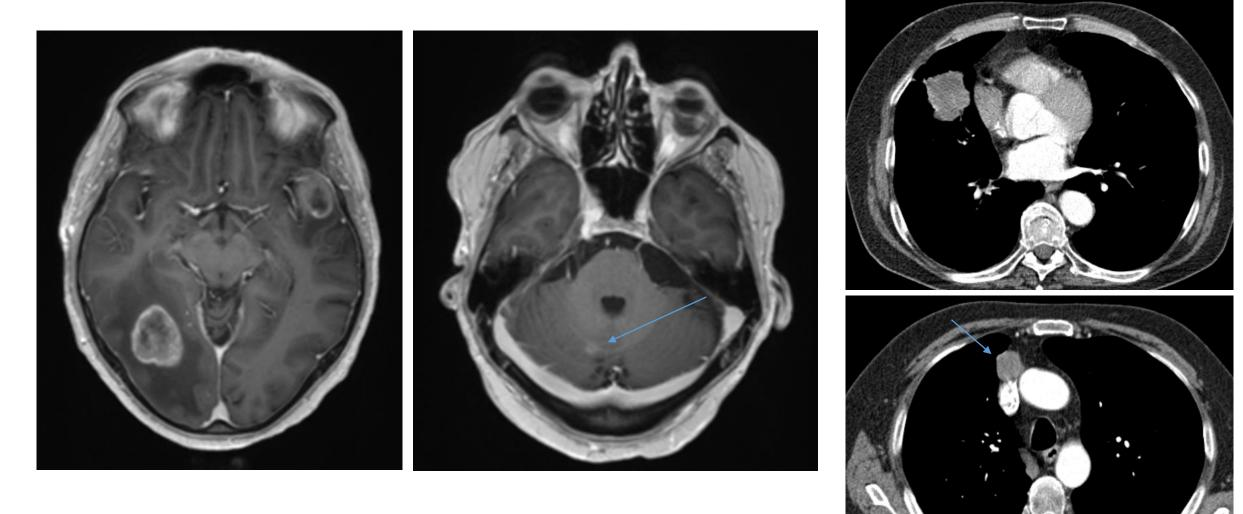

Patient 6: 1 brain metastasis, lung uncontrolled numerous small lesions, several other distant metastases

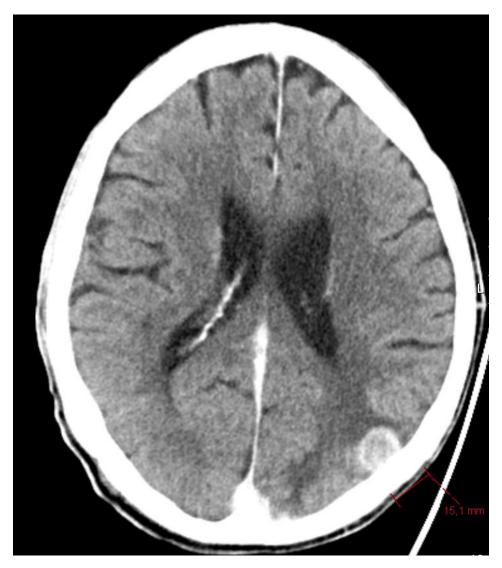

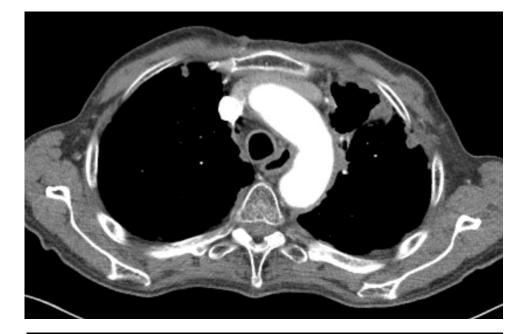

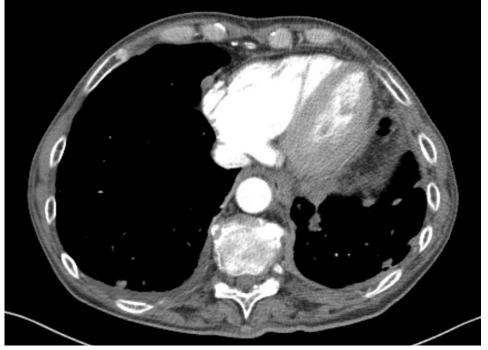

Patient 7: 1 brain metastasis, lung uncontrolled local stage IIIA, additional lung metastases

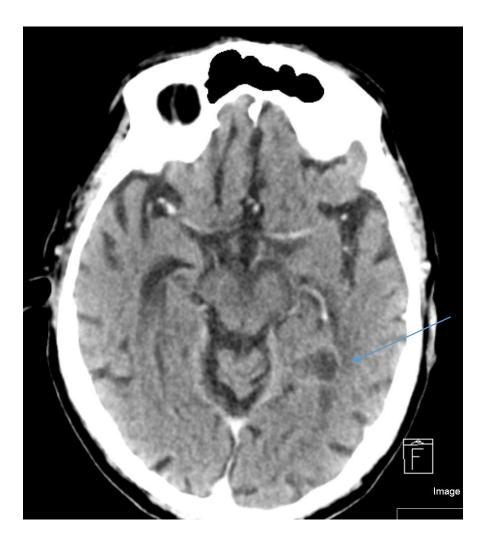

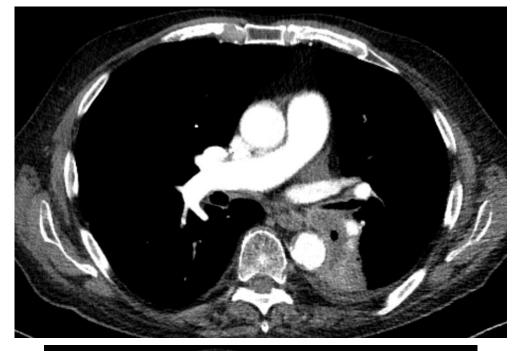

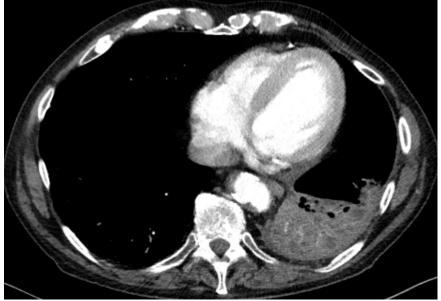

Patient 8: 7 brain metastases (all supratentorial), lung uncontrolled local stage IIIB, several other distant metastases

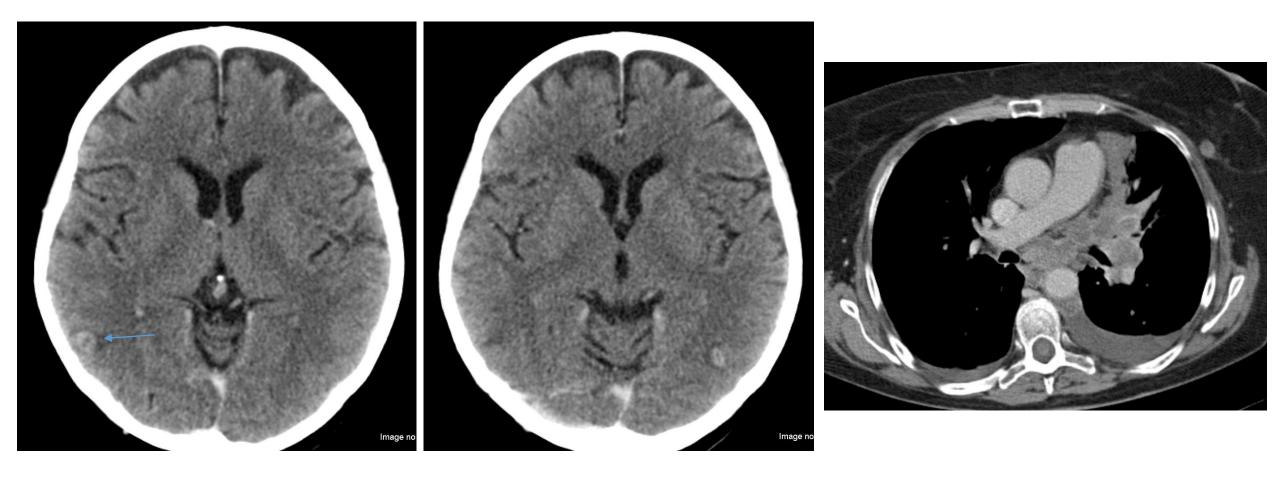

Patient 9: 2 brain metastases, lung uncontrolled local stage IIIB, several other distant metastases

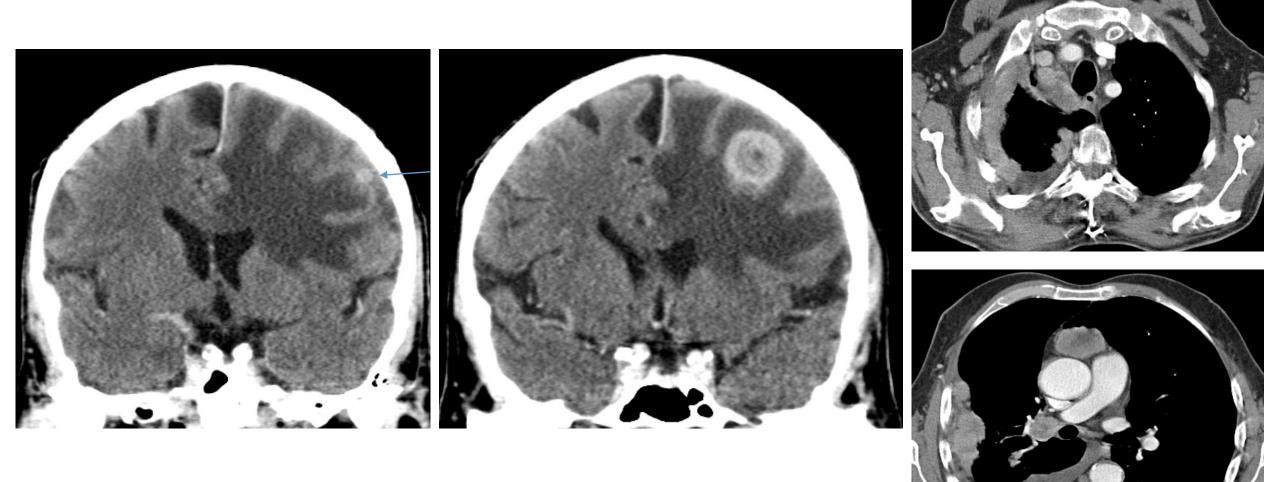

Patient 10: 6 brain metastases bilateral supratentorial, lung controlled, no other metastases

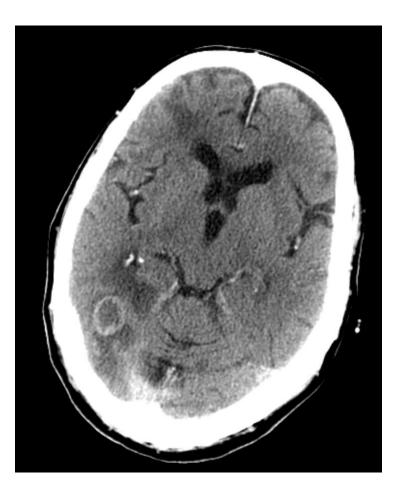

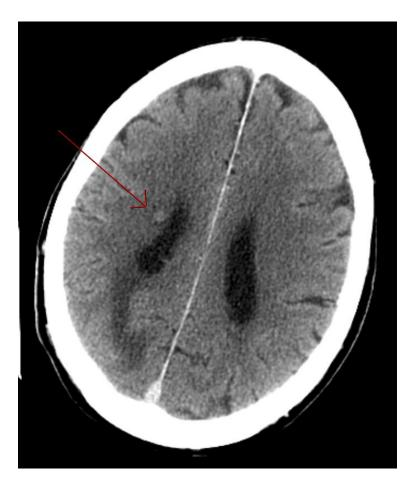

Patient 11: 5 brain metastases, lung controlled, adrenal gland metastases

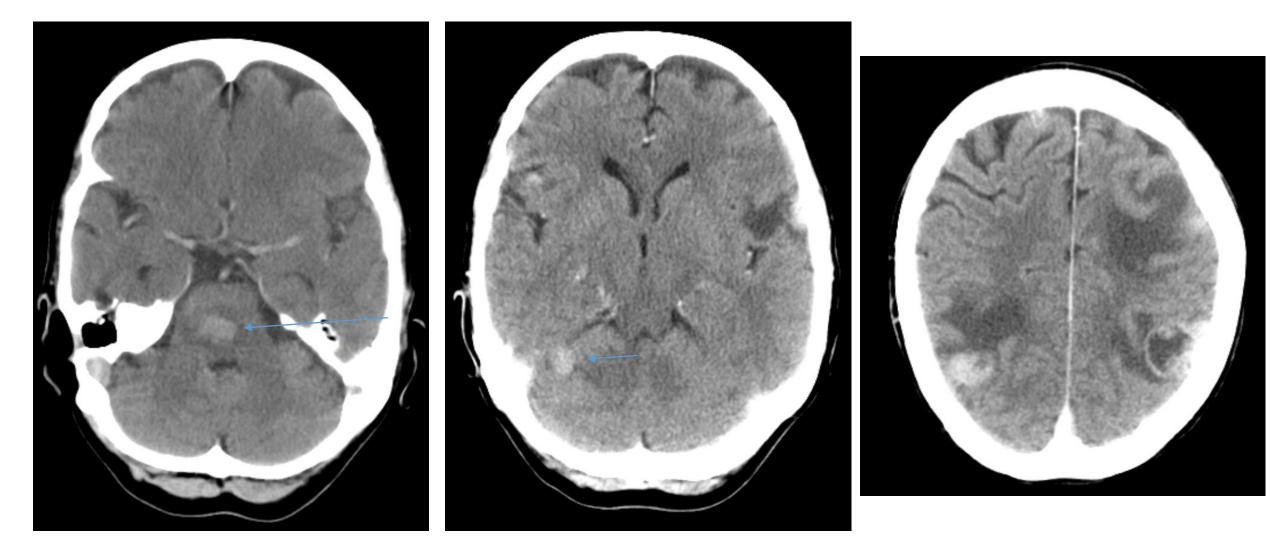

Patient 12: 4 brain metastases, lung controlled, bone metastases

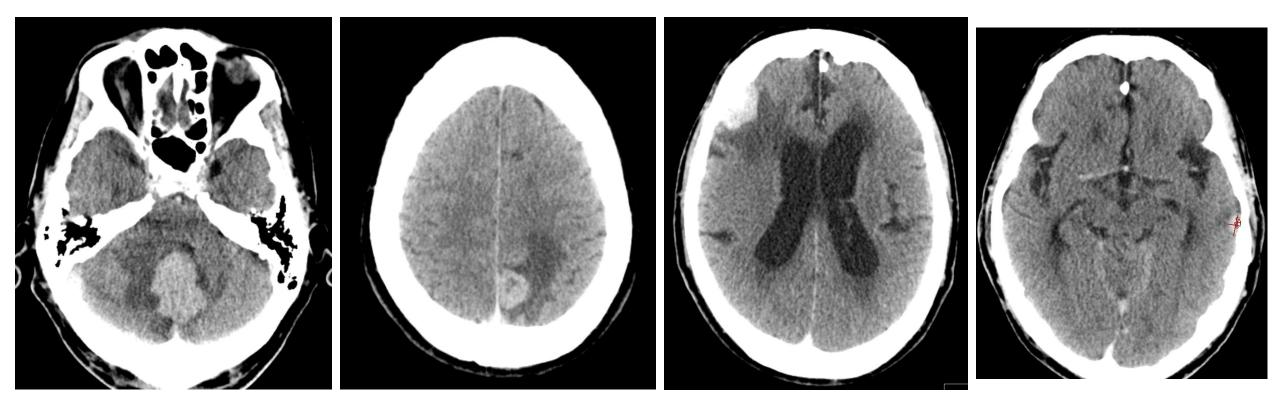

Patient 13: 7 brain metastases (2 infratentorial), lung controlled, several other distant metastases

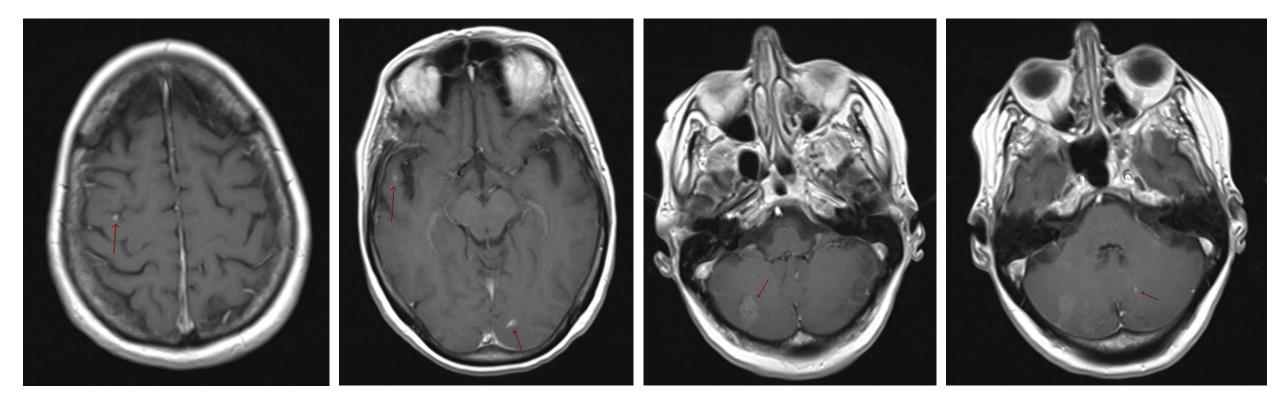

Patient 14: 3 brain metastases, lung uncontrolled local stage IIIB and pleural/lung metastases

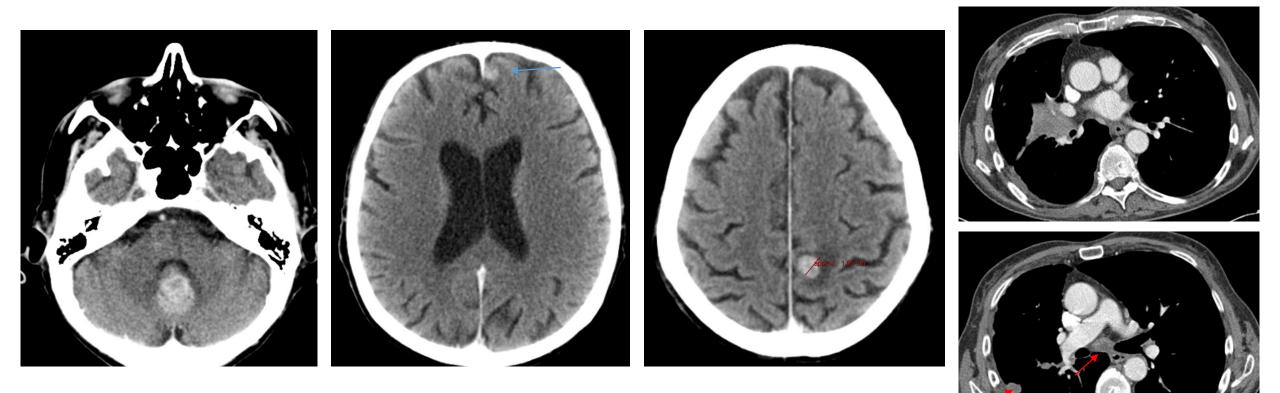

Patient 15: 18 brain metastases, lung controlled, several other distant metastases

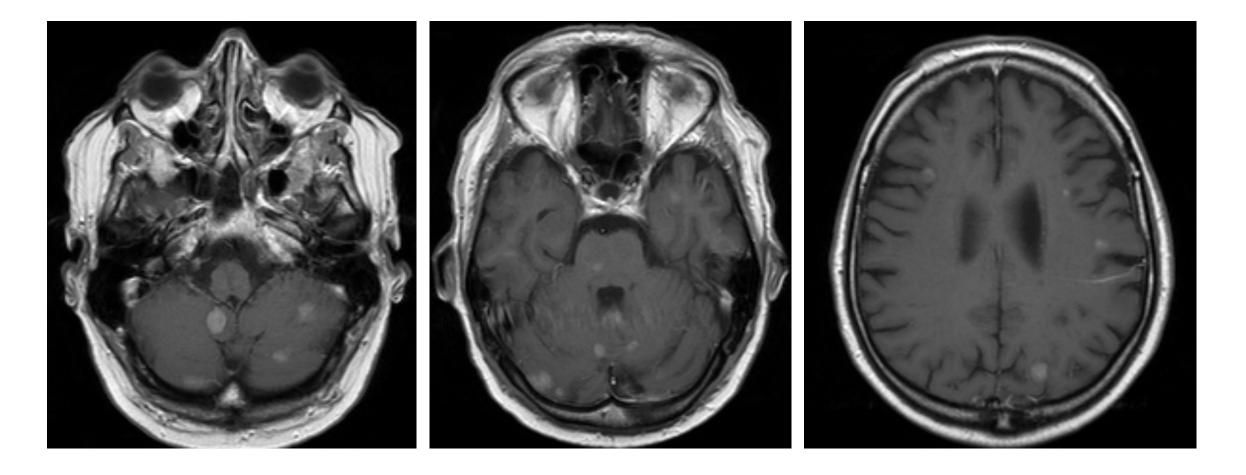

Patient 16: 4 brain metastases, lung controlled, lung metastases

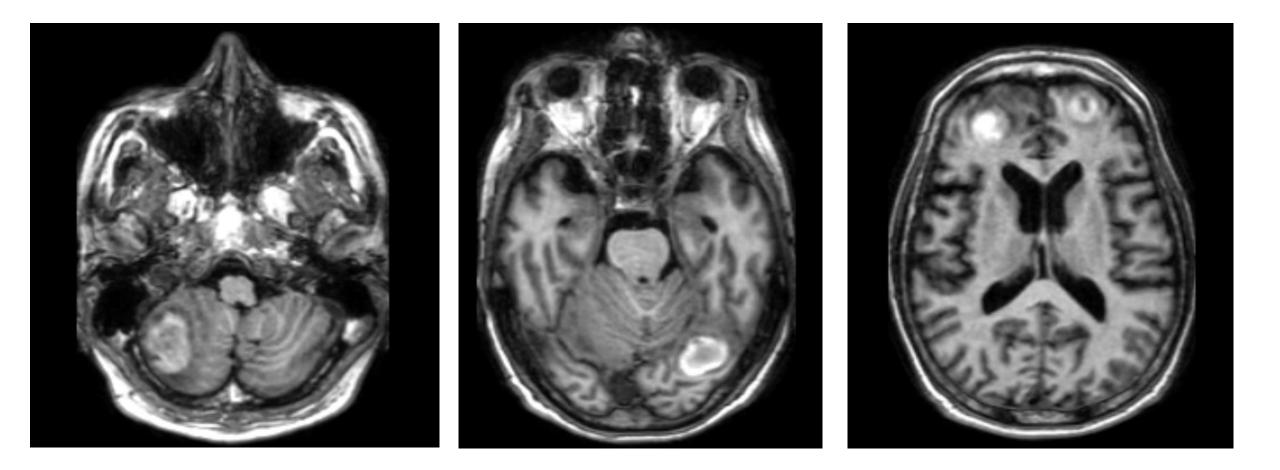

Patient 17: 7 brain metastases (all infratentorial), lung uncontrolled local stage IIIB, several other distant metastases



