Right common carotid artery

Right subclavian artery

Brachiocephalic trunk

Arch of Aorta



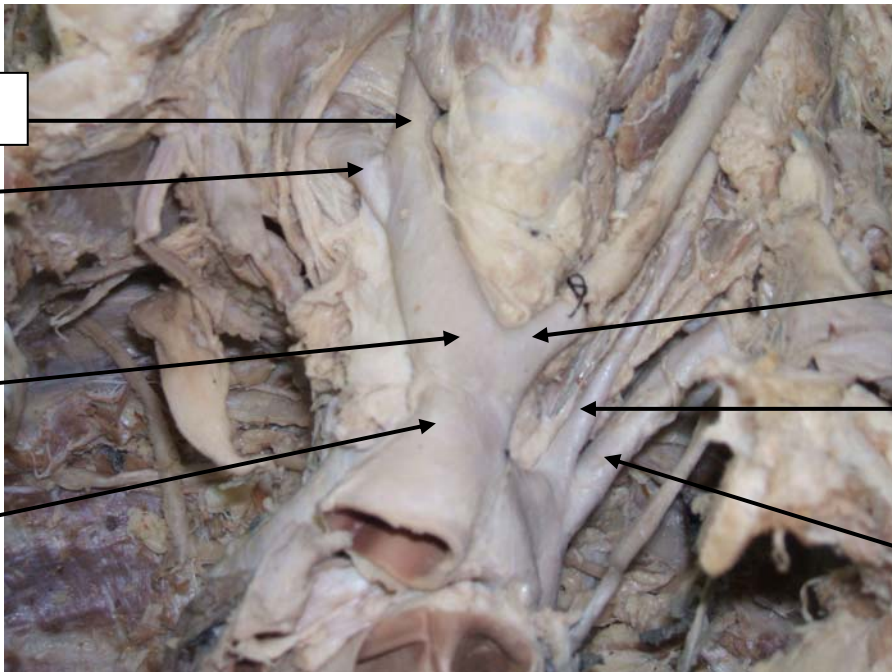

Left common carotid artery

Left vertebral artery

Left subclavian artery