# Minimal, mild and moderate head injuries

No additional risk factor (table 3) present \*



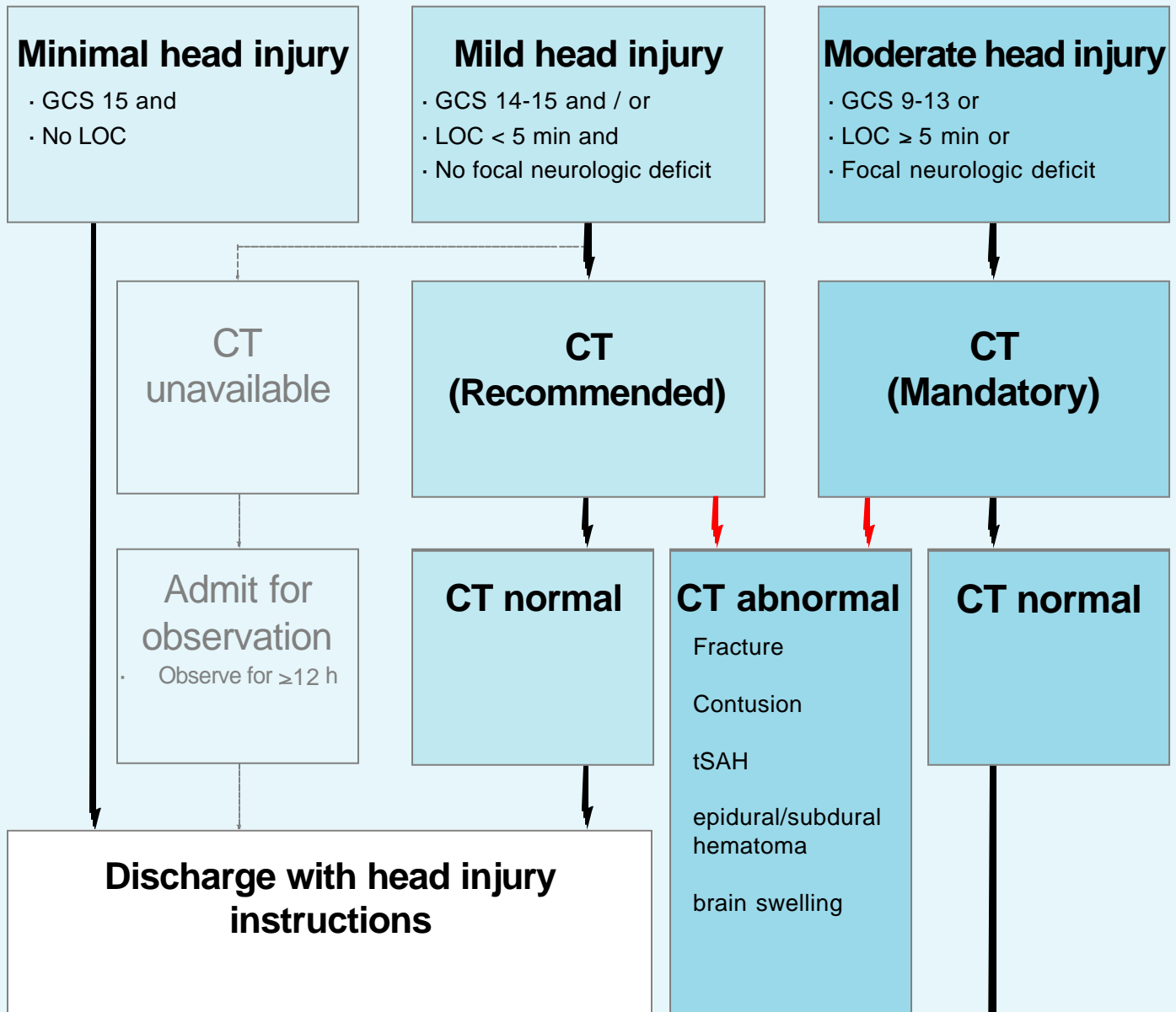

**\*Additional risk factors**  
(CT and admittance for observation mandatory)

Therapeutic anticoagulation (e.g. use of warfarin) or hemophilia

Radiographically demonstrated skull fracture

Clinical signs of depressed skull fracture or skull base fracture

Posttraumatic seizures

Shunt-treated hydrocephalus

Multiple injuries

**Admit for observation**

Consult neurotrauma center

Observe for ≥12 h

**Admit for observation**

Observe for ≥12 h

Consider consultation with neurotrauma center and new CT