a**Arm**

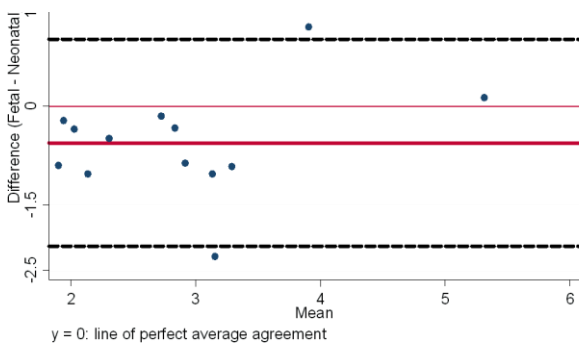

Correlation between difference and mean= -0,03

b**Subscapular**

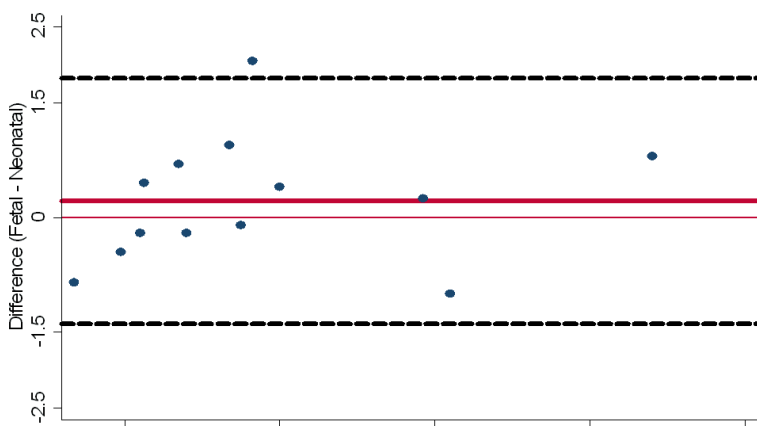

Correlation between difference and mean= 0,177

c**Abdomen**

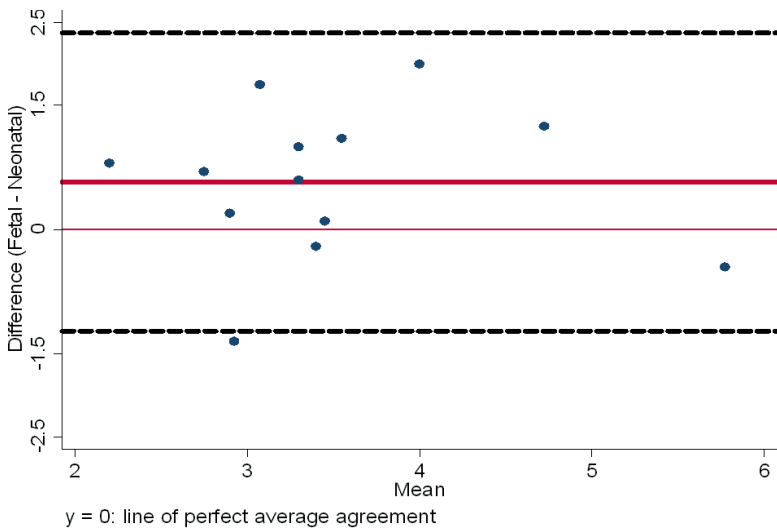

Correlation between difference and mean= -0,03