





Left Dorsal Rib

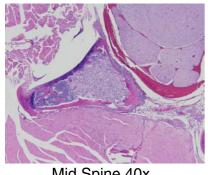

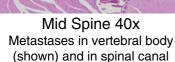

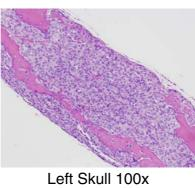

Metastasis in medullary cavity of bone

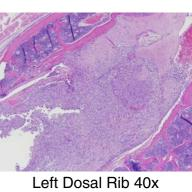

Metastasis in vertebral canal

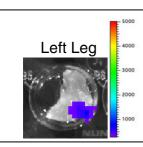

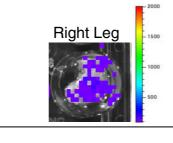

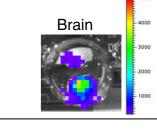

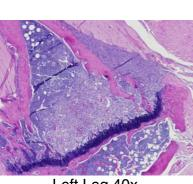

Left Leg 40x Micrometasis in tibia near growth plate

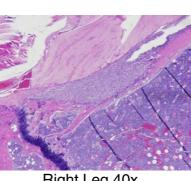

Right Leg 40x Micrometasis in periostal region near head of tibia

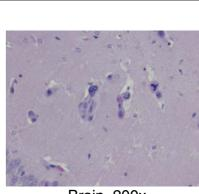

Brain 200x Micrometastases associated with vessels in hippocampus