

Anterior mediastinal nodes



Right para-aortic nodes



Abnormal focal uptake in pelvis
(?vagina or rectum)



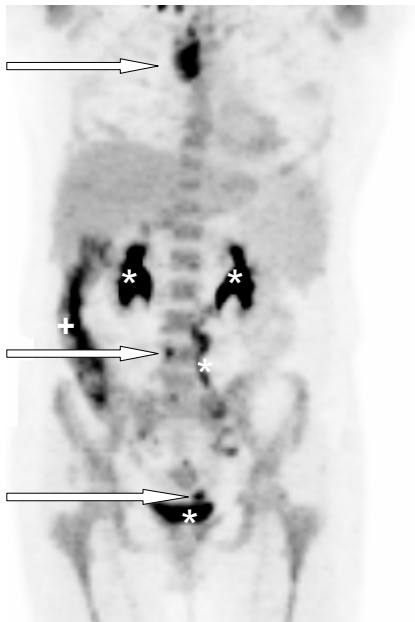

Normal renal tract excretion (*)
Normal colonic mucosal uptake(+)