The timeline of "Gestational breast cancer in a patient with crohn's disease: a case report of two sisters "

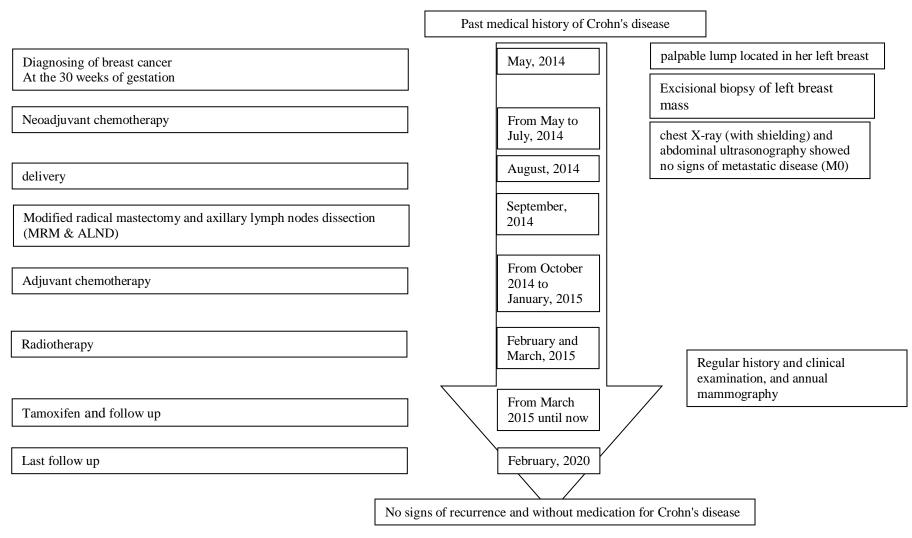

Figure 1. The timeline for patient 1.

The timeline of "Gestational breast cancer in a patient with crohn's disease: a case report of two sisters "

Family medical history included a younger sister diagnosed with breast cancer and Crohn's Disease palpable lump located in her right breast and Diagnosing of breast cancer May, 2014 nipple discharge MRM & ALND thoracic CT and bone scintigraphy were normal May, 2014 and did not show any signs of metastatic disease. From June to Adjuvant chemotherapy October, 2014 November and Radiotherapy December, 2015 Regular history and clinical examination, and From January Tamoxifen and follow up annual mammography 2015 until now February, 2020 Last follow up No signs of recurrence

Figure 2. The timeline for patient 2.