TIPS & TRICKS TO PERFORM RESPIRATORY MUSCLE **ULTRASOUND** IN ICU PATIENTS

PATIENT POSITION Diaphragm Diaphragm **Expiratory muscles** Use same position for repeated measurements

TIMING



- Best during T-piece SBT
- Measurements at start and end of SBT can be compared

PROBE HANDLING

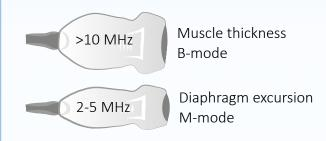

- Perpendicular to skin
- Mark probe location

VENTILATOR

Muscle thickness

Diaphragm excursion

- All settings, no NMBAs No support
- TFdi: SBT / low support No PEEP

PATIENT COOPERATION

2

If patient can follow instructions: Ask for a maximal breath

MEASUREMENTS

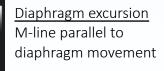

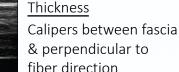

SYMMETRY

No asymmetric diaphragm dysfunction? Right hemidiaphragm can be used as proxy for whole diaphragm

- 1. Diaphragm excursion; 2. Diaphragm thickness and TFdi; 3. Rectus abdominis;
- 4. External & internal oblique, transversus abdominis; 5. Parasternal intercostal