

Date: July 2010 Diameter of main lesion: 27 mm

First ²¹³Bi-DOTATOC: Sep 2010 Diameter of main lesion: 47 mm

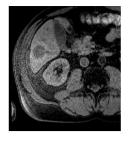

С

Date: January 2011 Diameter of main lesion: 27 mm

Supplement Figure 4: Initial tumor spread with multiple liver metastases that receive i.a. therapy with ¹⁷⁷Lu-DOTATOC (a). Two month later only one lesion was massively progressive (arrows in (a) and (b)) and received i.a. therapy with 1 GBq ²¹³ Bi-DOTATOC (b). In follow-up imaging partial remission was also demonstrated for this particular lesion (c).