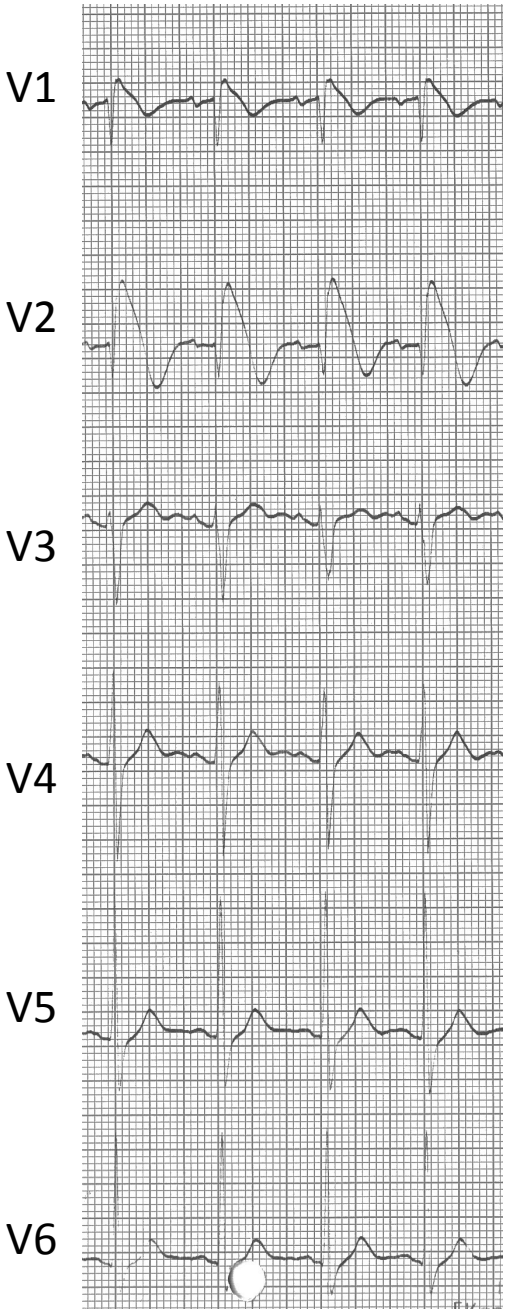

1A)

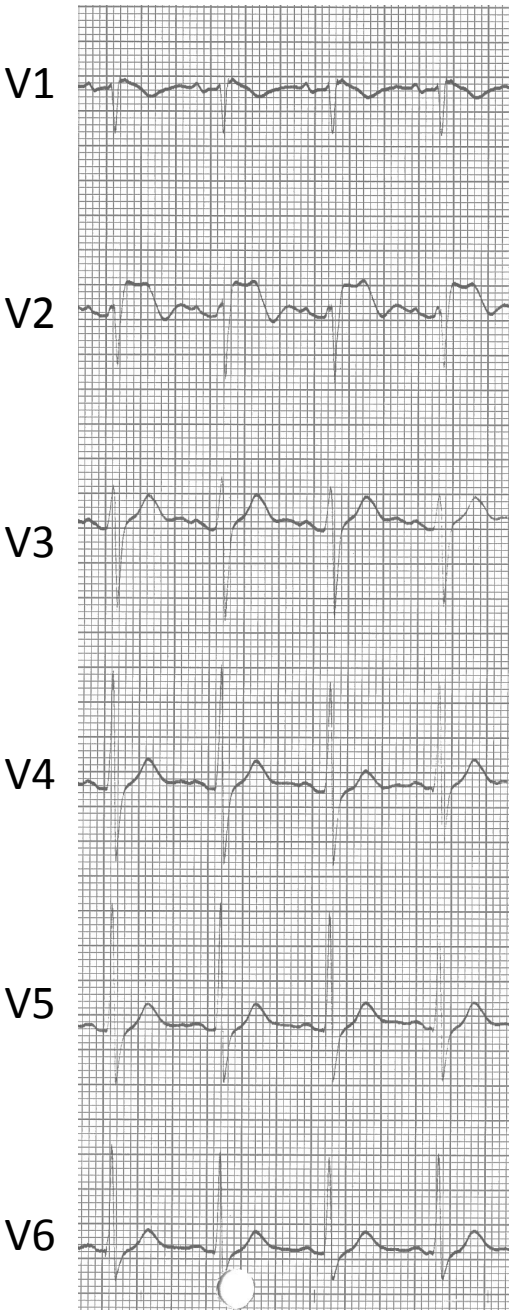

1B)

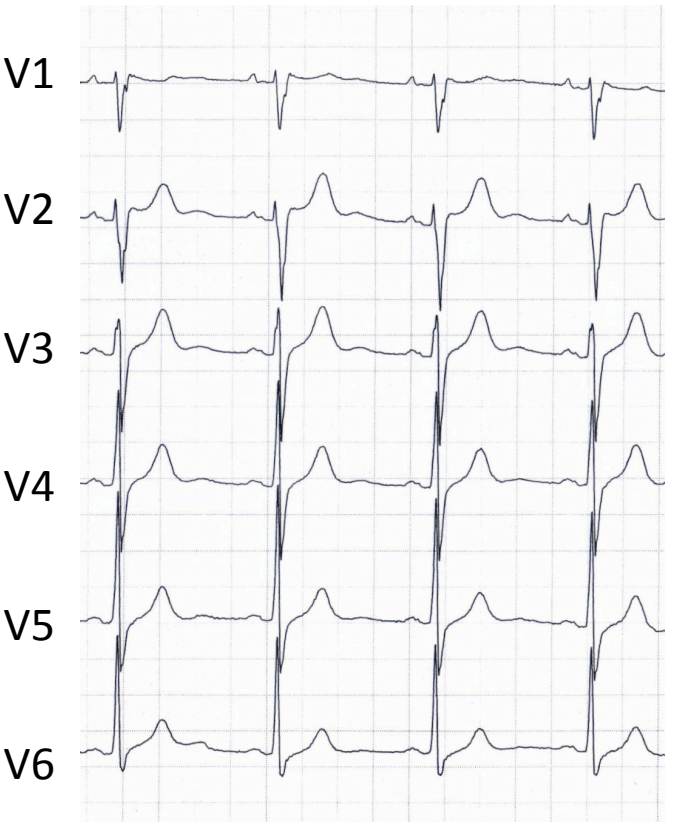

1C)

Figure 1. Alteration of ST change during febrile and non-febrile state of our patient. Fig.1A) Type-1 BrP, Fig.1B) Type-2 BrP and Fig.1C) Normal ECG during non-febrile state.